

Anatomical study on variations of fissures of lung

Kalai Anbusudar^{1,*}, S. Dhivya²

^{1,2}Assistant Professor, Dept. of Anatomy, Govt. Mohan Kumaramangalam Medical College, Salem, Tamil Nadu

***Corresponding Author:**

Kalai Anbusudar

Assistant Professor, Dept. of Anatomy, Govt. Mohan Kumaramangalam Medical College, Salem, Tamil Nadu

Email: anbujeanth@gmail.com

Abstract

Aim: This study is conducted to record the variations in fissures and lobes of lung which will be helpful for all clinicians and also of academic interest.

Materials and Methods: The study was undertaken in 25 pairs of cadaveric specimens. The lungs were exposed to study the morphological features like number, fissures and lobes. Presence of anatomical variations was observed and photographed.

Results: 11 right side lungs showed incomplete horizontal fissure. In 5 right lungs there was no horizontal fissure. Incomplete oblique fissure was found in 7 right lungs. 2 right lungs did not have any fissures. 8 left lungs exhibited incomplete oblique fissure.

Conclusion: A detailed knowledge of the anatomy of the fissures of lung is essential for the proper interpretation of radiological images like X- ray, CT scan and MRI for the radiologists, cardiothoracic surgeons performing lobectomies, and segmental resections. Furthermore, the knowledge of fissures and lobes of lungs is important for the surgeons to properly manage the potential problems which may be encountered during surgery.

Keywords: Lungs, Horizontal fissure, Oblique fissure, Variations.

Introduction

Lungs are vital organs of respiration situated in the thoracic cavity, on either side of the heart. Each lung is divided by fissures into lobes. The right lung has 3 lobes separated by the oblique and horizontal fissures. The oblique fissure of the right lung separates the superior and middle lobe from the inferior lobe and the horizontal fissure separates the superior lobe from the middle lobe. The left lung has 2 lobes, superior and inferior, separated by a single oblique fissure. The oblique fissure begins at the postero-superior aspect of the hilum at level of the 5th thoracic spine, crosses the posterior border about 6cm from the apex of the lung at the level 4th thoracic spine. On the sternocostal surface the fissure follows the 6th rib and crosses the inferior border near its anterior end. It then passes backwards onto the mediastinal surface to end at the inferior aspect of the hilum. The horizontal fissure seen only on the right lung, starts at the oblique fissure at the mid-axillary line, it runs across the costal surface in level with the 4th costal cartilage and passes onto the hilar surface to end in front of the hilum¹.

Materials and Methods

During the routine dissection for undergraduate medical students the variation in fissures of lung have become a frequent entity, which prompted the authors to do this study. The study was undertaken in the department of anatomy, Government Mohan Kumaramangalam Medical College, Salem on 25 pairs of cadaveric lung specimens. 25 properly embalmed cadavers containing lungs were dissected. The lungs were exposed to study the morphological features like

number, fissures and lobes. Presence of anatomical variations was observed.

The anatomical classification proposed by craig and walker² was followed to determine the presence and completeness of fissures.

Craig and walker classifications

Grade	Classification
Grade I	Complete fissure with entirely separate lobes, the lobes being held together only at the hilum by the bronchi and pulmonary vessels.
Grade II	Complete visceral cleft but parenchymal fusion at the base of the fissure.
Grade III	Visceral cleft evident for a part of the fissure, i.e. the fissure does not extend up to the hilum.
Grade IV	Complete fusion of lobes with no evident fissure

Results

Right lung: Incomplete horizontal fissure was found in 11 specimens out of 25 right sided lungs (Fig. 1). There was absence of horizontal fissure in 5 specimens (Fig. 2).



Fig. 1: Incomplete horizontal fissure right lung



Fig. 2: Absent horizontal fissure right lung

7 specimens were exhibited incomplete oblique fissure (Fig. 3).



Fig. 3: Incomplete oblique fissure right lung

No fissure was found in 2 right sided lungs out of 25 specimens (Fig. 4).



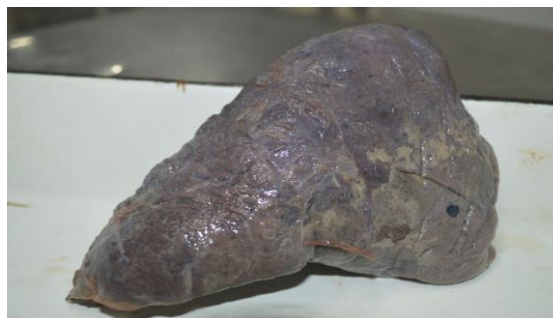

Fig. 4: No fissures right lung

Left lung: The oblique fissure was incomplete in 8 specimens out of 25 left sided specimens (Fig. 5).



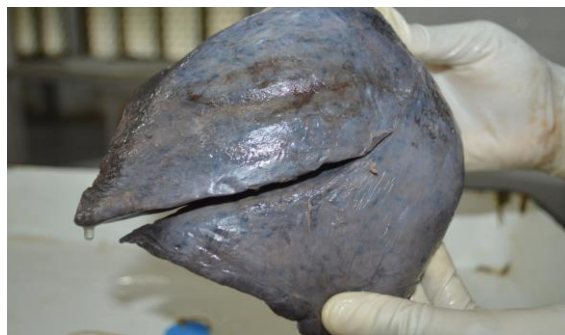

Fig. 5: Incomplete oblique fissure left lung

Discussion

Development of lung: During the 4th week of embryonic period, the respiratory diverticulum appears as a ventral growth from the endodermal foregut. The diverticulum expands caudally into the surrounding mesenchyme and gives rise to two buds, right and left. At the beginning of the 5th week each of these buds enlarges to form right and left main bronchi. The right then forms three secondary bronchi and the left, two. Each lung then develops by a process of repeated dichotomous branching of the secondary bronchi. After several generations of branching, bronchopulmonary segments are formed³.

In the fetal period, spaces of fissures separate the individual bronchopulmonary segment. During development these fissures are obliterated except along 2 planes in case of right lung and one plane in case of the left lung as the oblique and the horizontal fissures⁴.

Absence or incomplete oblique or horizontal fissures could be due to obliteration of these fissures either completely or partially.

Several authors have reported the anomalous fissures and lobes.

Table 1 compares the work of previous authors regarding the prevalence of fissures of lung with our present study.

Prevalence of incomplete horizontal fissure of right lung in our study was 44% which was higher than in previous works by Bincy et al⁹ 2014 (35.38%), Medlar⁵ 1947 (17.1%) and Lydia et al¹⁰ 2014 (25%). On the other hand it was less prevalent than in earlier reports by various authors. [Meenakshi et al⁷ 2004 (67%), Jacob et al⁸ 2013 (83.4%), and Amit magadam¹¹ 2015 (52.5%)].

Present study reported greater prevalence of absence of horizontal fissure of right lung (20%) than the reports published by Meenakshi et al⁷ 2004 (16.6%), Jacob et al⁸ 2013 (6.6%), Lydia et al¹⁰ 2014 (11.11%) and Bincy et al⁹ 2014 (3.07%) whereas it provided a lower prevalence than works by other authors Medlar⁵ 1947 (45.2%) and Bergman⁶ et al 2008 (21%).

The presence of incomplete oblique fissure of right lung was in the frequency of 28% in our study which was lower than the findings of Meenakshi et al⁷ 2004 (36.6%), Bergman et al⁶ 2008 (30%), and Jacob et al⁸ 2013 (50%). The present study result was higher than Lydia et al¹⁰ 2014 (5.55%) and Bincy et al⁹ 2014 (3.07%).

32% of left lung in the current study showed incomplete oblique fissure whereas the previous studies reported the incidence of this variations as 7.5% to 46.6%. [Amit magadam¹¹ 2015, Lydia et al¹⁰ 2014, Bergman et al⁶ 2008 and Meenakshi et al⁷ 2004].

There were no fissures in 8% of right lung in our study. But it was 4.8% in a study by Medlar⁵ 1947.

We did not find even a single case of absence of fissures in left lung which was reported by Medlar⁵ in 1947 as 7.3%.

Author	Right Lung				Left Lung		No Fissures	
	Horizontal Fissure		Oblique Fissure		Oblique Fissure		Right Lung	Left Lung
	Incomplete	Absent	Incomplete	Absent	Incomplete	Absent		
Medlar et al 1947	17.1%	45.2%	25.6% -30%	-	10.6%-18%	7.3%	4.8%	7.3%
Meenakshi et al 2004	63.3%	16.6%	36.6%	-	46.6%	-	-	-
Bergman et al 2008	67%	21%	30%	-	30%	-	-	-
Jacob et al 2013	83.4%	6.6%	50%	3.4%	38.9%	-	-	-
Lydia et al 2014	25%	11.11%	5.55%	-	2.5%	-	-	-
Bincy et al 2014	35.38%	3.07%	3.07%	-	15.06%	-	-	-
Amit magadam 2015	52.5%	-	-	10%	7.5%	-	-	-
Present study	44%(11)	20%(5)	28%(7)	-	32%(8)	-	8%(2)	-

The presence of fissures facilitates movement of the lung lobes with respect to one another and allows distension of the lobes and uniform expansion of the whole lung during respiration 12. They serve as reliable landmarks while locating and evaluating the extent of lung lesions 13. They play a major role in planning operative surgeries such as lobectomies and pulmonary resections.

Conclusion

Current study indicates that incomplete horizontal fissure in right lung was more and there was no fissures in few right lungs.

To avoid and minimize the mortality and morbidity associated with the invasive procedures of lungs the radiologists and the surgeons must be aware of variations of fissures and lobes of lungs. Anatomical knowledge of fissures of lung is helpful for explaining the various radiological appearances of interlobar fluid. An incomplete fissure is also a cause of post-operative air leakage. Hope this study will be helpful for all above mentioned practitioners.

Conflict of interest: None

References

1. Standring. S. 2008. Gray's Anatomy. 40th edn. Churchill Livingstone, Elsevier.
2. Craig SR, Walker WS. A proposed anatomical classification of the pulmonary fissure. J R Coll surg (Edin) 1997;42:233-34.
3. Sadlar T.W. 2004. Langman's Medical Embryology. 9th ed. Lippincott Williams & Wilkins. Batimore, Maryland. Pp. 223-284.
4. Larsan WJ. Human Embryology. New York, Churchill Livingstone. 1993;111-130.
5. Medlar EM. Variations in interlobar fissures. AJR 1947;57:723-25.

6. Bergman RA, Afifi AK et al. 2008. Variations in peripheral segmentation of right lung and base of the right and left lungs. Illustrated encyclopedia of human anatomic variations.
7. Meenakshi S et al. 2004. Morphological variations of the lung fissures and lobes. Indian J. Chest. Dis. Allied. Sci. 46;179-182.
8. Jacob S. M, & Pillay. M. 2013, variations in the interlobar fissures of lungs obtained from cadavers of South Indian Origin; Int. J. Morphol. 31(2):497-499.
9. Bincy M. George, Satheesha B. Nayak, Sapna Marpalli, 2014. Morphological variations of the lung; a study conducted on Indian cadavers, Anat Cell Biol. 2014;47:253-258.
10. Lydia S. Quadros, Ramesh Palanichamy and Antony S. D'souza. 2014, variations in the lobes and fissures of lungs- a study conducted in south Indian lung specimens. Eur. J. Anat.18(1);16-20.
11. Magadam A., Dixit D., Bhimalli S., Fissures and lobes of lung – An Anatomical Study and its clinical significance. Int. J. Current Research and Review (ICRR). 2015;7(3):08-12.
12. Rosse C., Gaddum-Roose P. Hollinshed's Textbook of Anatomy. Philadelphia; Lippincott- Raven; 1977;441-61.
13. Kent EM., Blades B. The surgical anatomy of the pulmonary lobes. J Thorac Surg. 1942;12;18-30.